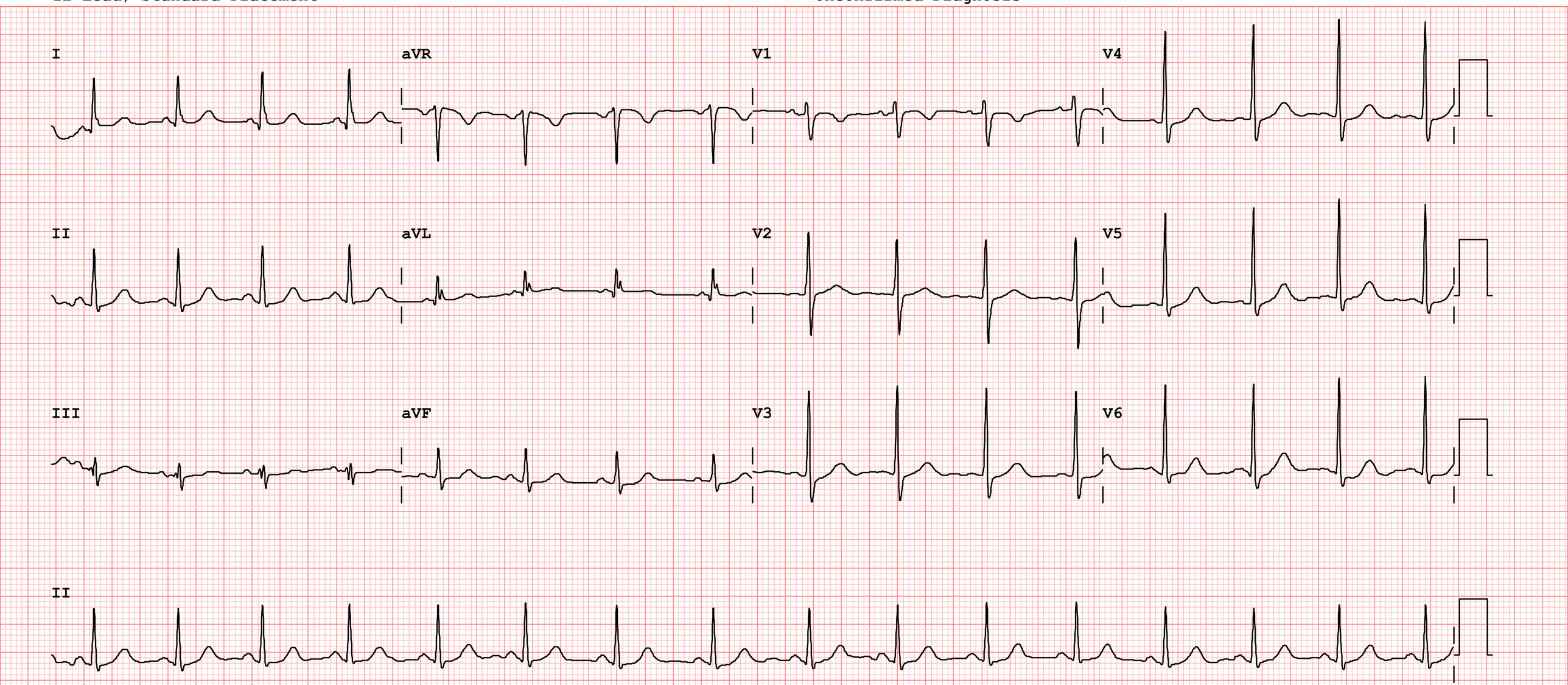
SOMA KARUNASRI 26/10/2020 15:19:49

40 Years Female SRINIVASA HEART CENTRE,HNK,WGL.

Rate	95	. SINUS RHYTHM.....normal P axis, V-rate 50- 99
RR	632	. SHORT PR INTERVAL.....PR <110mS
PR	109	. ABNORMAL R-WAVE PROGRESSION, EARLY TRANSITION.....QRS area>0 in V2
QRSD	89	. BASELINE WANDER IN LEAD(S) V6
QT	356	
QTcB	448	
QTcF	415	
--AXIS--		
P	48	
QRS	27	
T	40	

- BORDERLINE ECG -

12 Lead; Standard Placement Unconfirmed Diagnosis



Device: Speed: 25 mm/sec Limb: 10 mm/mV Chest: 10.0 mm/mV F 60~ 0.15-150 Hz 100B CL P?